Dr. Larry Brown's system of "Esthetic Orthodontics" is used in these early mixed-dentition, non-extraction cases. This system of *Esthetic Diagnosis and Treatment Mechanics, combined with the* Straight Wire Appliance (SWA) is used as a "fixed functional appliance" in order help eliminate Dysfunctional Habits and then to enact "Growth Modification" so as to *change the face.*

Case: female, dental age 10 years; Severe CLII dental and skeletal malocclusion with anterior openbite tendency and 13 mm overjet. Various soft tissue dysfunctional habits.

Beginning of "2 phase case"

After 12 months – end of "1st Phase"

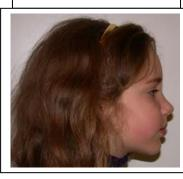

After 22 months – all dysfunctions are under control

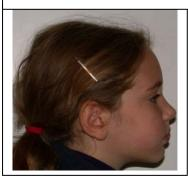

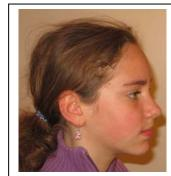

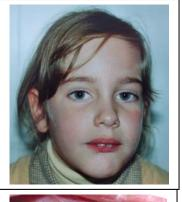



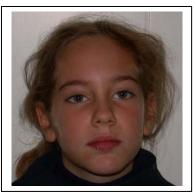



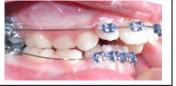

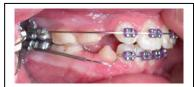

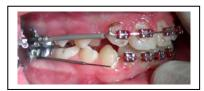

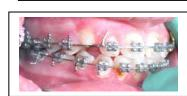

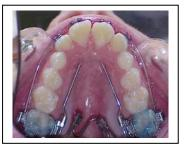

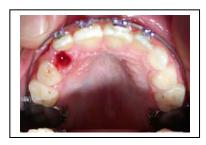

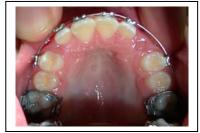

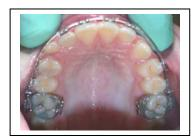

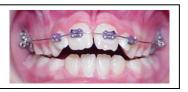

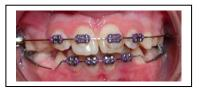

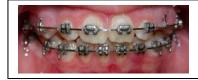

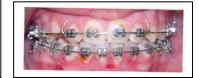

Final













